

Background and aim

Our aim is to review the presentation, identification and treatment of a poorly recognised, reversible cause of blindness in the rehabilitation setting. At ABI Rehabilitation, we know of only five clients admitted with Terson's syndrome in the last five years; three of which were not diagnosed until they were admitted to rehabilitation.

Vitreous haemorrhage (VH) associated with subarachnoid haemorrhage (SAH) is known as Terson's syndrome. Previously thought to be a rare complication of SAH, recent studies suggest incidence as high as 40-50%^{2, 3, 4} The exact mechanism remains unclear. The leading hypothesis is that bleeding in the eye occurs from sudden elevation of pressure within the retinal venous system due to rapid increase in intracranial pressure (ICP). Terson's syndrome is the most serious form of intraocular haemorrhage associated with SAH and usually results in blindness.

Case Report

49 yr old male, working full-time and driving. Smoker. Called ambulance due to headaches and visual changes. Diagnosed with SAH due to anterior communicating artery (ACoA) aneurysm.

1. Early course

2. Assessment

- Acute hospital admission: cognitive deficits, "cortical blindness", "challenging
- Central vision loss, unable to see person when ulletstanding directly in front – right peripheral vision unreliable - inaccurately describing

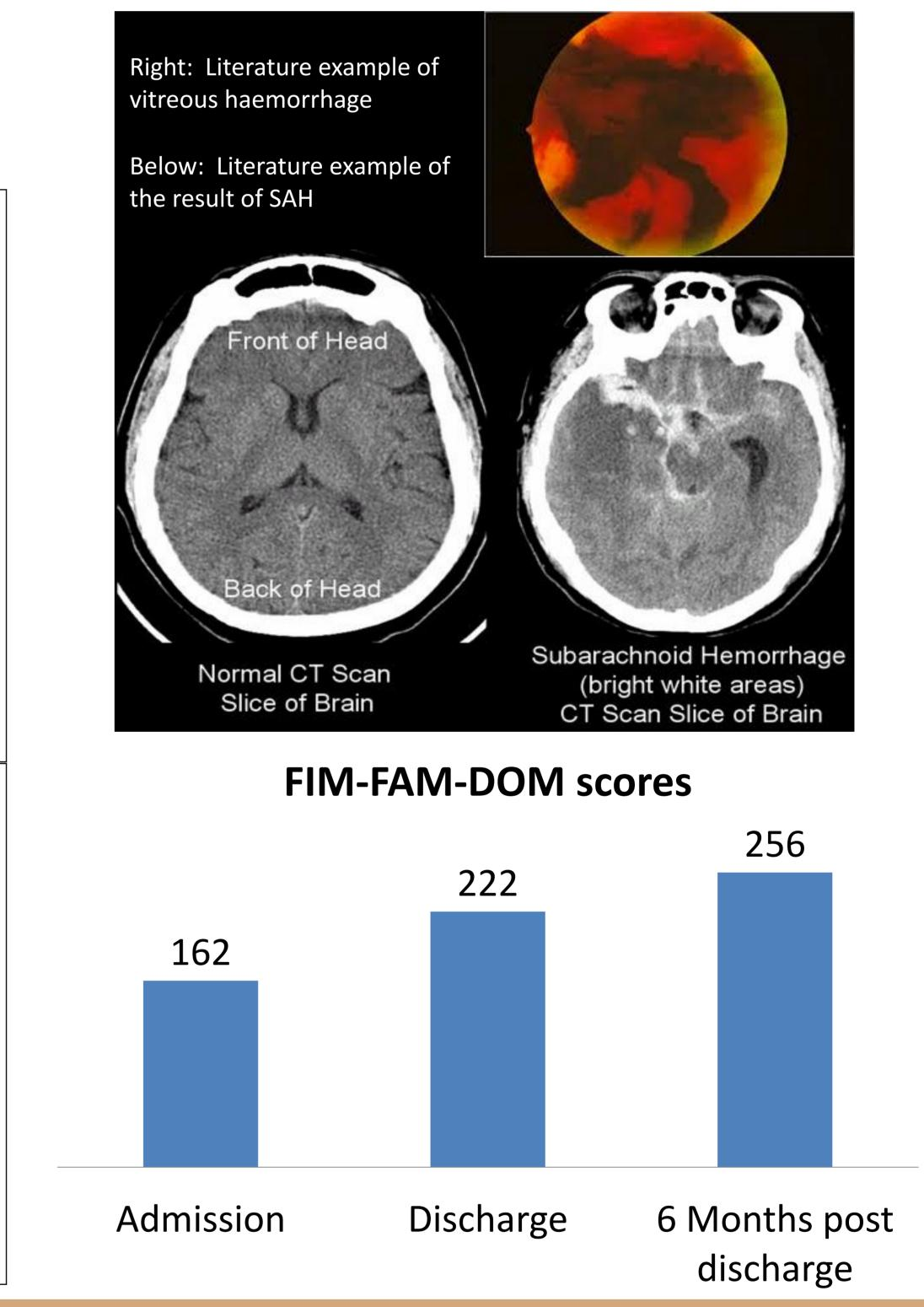

behaviours",
disorientation, visual
hallucinations.
Admission to ARI

Admission to ABI Rehabilitation was 6 weeks after aneurysm rupture

person, accurate description within left peripheral vision.

- Pupils responsive to light, fundoscopic exam revealed dense black vitreous, unable to see retina.
- Supervision mobilising indoors/outdoors, set-up assistance for feeding and for showering.

3. Interventions

- Emotional support for client and partner for distress due to vision loss
- Referral to Blind Foundation, compensatory visual strategies trialled
- Urgent referral to Ophthalmology; urgent surgery scheduled once diagnosis confirmed.
- Discharge home -no attendant care needs, Vocational referral. Blind Foundation no longer required.

4. Six-months follow-up

- **Received visual** clearance to return to driving – private and commercial licenses.
- Working full-time.
- Client reports high level of function and life satisfaction.

Discussion

Terson's syndrome:

- A reversible cause of blindness in SAH.
- More common than previously believed. lacksquare
- Remains under-recognised. ${}^{\bullet}$
- May be mistaken for cortical blindness. \bullet
- Overall remains a predictor of poor prognosis. lacksquare

For the rehabilitation professional:

 Increased awareness of this syndrome may lead to earlier identification and restoration of sight.

•This case supports the need for fundoscopic examinations for patients with visual impairment following SAH or traumatic brain injury (TBI).

•Support early surgery to enhance rehabilitation outcomes and length of stay.

References

1. Cebulla, C.M, Minning, C., Pratt, C., & Lubow, M. (2013). Charles Bonnet syndrome and Terson's syndrome from subarachnoid haemorrhage: good news from bad news. Graefes Archives for Clinical and Experimental Opthalmology, 251 (3), 1021-1022.

2.Czorlich, P., Skevas, C., Knospe, V., Vettorazzi, E., Richard, G., Wagenfeld, L., Westphal, M.& Regelsberger, J. (2015). Terson syndrome in subarachnoid haemorrhage, intracerebral haemorrhage, and traumatic brain injury. Neurosurgical Review, 38, 129-136.

3.Obuchowska, I., Turek, G., Mariak, Z., & Mariak, Z. (2014). Early Intraocular Complications of Subarachnoid Haemorrhage after Aneurysm Rupture. Neuro-Ophthalmology, 38(4), 199-204.

McCarron, M.O., Alberts, M.J. & McCarron, P. (2004). A systematic review of Terson's syndrome: frequency and prognosis after subarachnoid haemorrhage. Journal of Neurology Neurosurgery & Psychiatry, 75, 491-493.

4. Medele, R.J., Stummer, W., Mueller, A.J., Steiger, H.J & Reulen, H.J. (1998). Terson's syndrome in subarachnoid hemorrhage and severe brain injury accompanied by acutely raised intracranial pressure. Journal Neurosurgery, 88, 851-854.

5. Turner-Stokes, L. (2009). The UK FIM+FAM (Functional Assessment Measure) version 2.

The 5th biennial New Zealand Rehabilitation Conference 13-17 October 2015, Wellington.

Data was gathered incidental to standard service delivery through ABI Rehabilitation New Zealand, Ltd. Views and/or conclusions in this report are those of the author(s) and may not reflect the position of funding or governmental agencies.

ABI Rehabilitation New Zealand Ltd.



09-831-0070 (Auckland) 04-237-0128 (Wellington) www.abi-rehab.co.nz enquiry@abi-rehab.co.nz